



CrownBio
CONNECTING SCIENCE TO PATIENTS

Hepatic Lipidosis and Fibrosis in Obese, Dysmetabolic, and Diabetic Non-Human Primates Quantified by Noninvasive Sonography

Haihua Gu^{1*}, Yongqiang Liu^{2*}, Hui Wang¹, Bingdi Wang¹, Guofeng Sun¹, Xiaoli Wang¹, George Aoyagi¹, Yong-Fu Xiao¹, Keefe Chng², Yao-Ping Lin³, Jinhu Wang⁴, Yixin (Jim) Wang^{1,2#}

Crown Bioscience, Inc. Taicang, China¹ and Kannapolis at DHMRI, NC - USA², Department of Medicine, Taipei Veterans General Hospital, Taiwan³, Department of Laboratory Medicine, Taicang Affiliated Hospital of Soochow University, Taicang, China⁴

INTRODUCTION

Liver biopsy is the gold standard for clinical diagnosis of nonalcoholic fatty liver disease (NAFLD)/steatohepatitis (NASH), however, the procedure is invasive, costly and prone to sampling error because of heterogeneous pathology in the liver. We present a noninvasive sonographic method coupled with software image analysis to quantify hepatic lipidosis in correlation with multiple dysmetabolic and liver fibrosis biomarkers in 36 cynomolgus monkeys with normal, obese, dysmetabolic and diabetic metabolic phenotype. Both the hepatic/renal echo-intensity ratio (H/R = 1.69 ± 0.12 vs 1.36 ± 0.09) and hepatic echo-intensity attenuation rate (HA = 0.41 ± 0.07 vs 0.17 ± 0.04 MHz/cm) were significantly higher in the obese (n=14) compared to control (n=22) monkeys. Ultrasound indices highly correlated with multiple metabolic risk factors such as hyperlipidemia, liver fibrosis indices, body mass index (BMI), Alanine/Aspartate Transaminase (AST/ALT), diabetes (BARD) score, fibrosis-4 (FIB4), and AST to platelet ratio index (APRI).

METHODS

Ultrasound imaging was performed with ProSound SSD-3500SX (Hitachi Aloka Medical, Ltd. Tokyo, Japan) with a 3.5 – 5 MHz convex transducer by 2 different radiologists blinded to the metabolic status of the animals during scanning and imaging analysis. All the instrument settings, including “gain”, “depth”, “time-gain compensation”, etc. were fixed for each measurement. Representative images of the liver, kidney and surrounding organs were captured at different defined angles. All digitized ultrasound images were analyzed by 2 radiologists involved in scanning, using Image J software (version 1.41, NIH, Bethesda, MD).

RESULTS

Liver parenchyma from control NHP (Figure 1, left) had homogeneous echo texture with similar or a slightly higher echogenicity when compared to the parenchyma of the kidney cortex and spleen. In contrast, in obese NHPs we observed fatty liver Figure 1, (right) with a greater echogenicity (bright liver) than the kidney cortex and spleen parenchyma. As shown in Figure 1, the average echo-intensity for the liver parenchyma (but not the kidney cortex) was significantly higher, with a greater H/R ratio (right) in the obese than control group. Figure 2 shows the comparison of echogenicity and echo-intensity attenuation rate between control and obese subjects using near and far field liver ultrasound images. Linear regression analysis revealed a strong positive correlation (Figure 3) between the H/R ratio with FIB4 (A), APRI (B) and BARD (C), but not with CK-18 (D). Animals with high H/R ratio had significantly higher liver fibrosis indexes except for CK-18, and lower platelet counts than those with low H/R ratio (Table 1). Furthermore, at a defined threshold for each risk factor, the univariable and multivariable analysis revealed that BMI, total fat, FBG, HbA1c, TG, HA, as well as the liver fibrosis indices except for CK-18 and platelet counts were significantly associated with H/R ratio (Table 2).

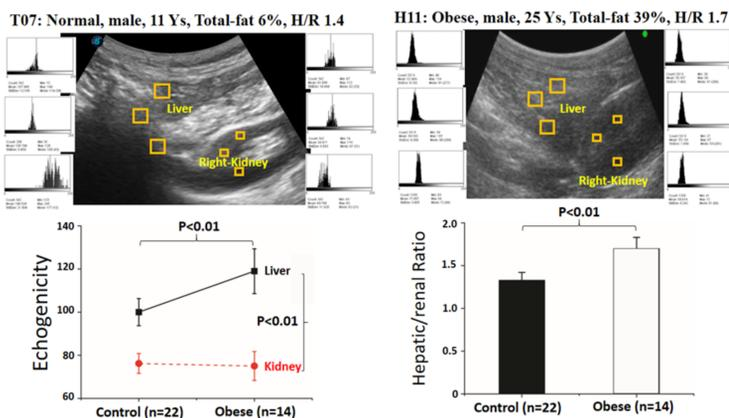

Fig. 1: Hepatic/renal echo-intensity ratio. Representative ultrasound images show selected regions of interest (ROI, Square) for measurement of echo-intensity in the liver parenchyma and kidney cortex regions from a representative normal (left) and obese (right) NHP (top) and average echo-intensity in the liver parenchyma and kidney cortex (left) and hepatic/renal ratio (H/R, right) in the control and obese groups (bottom).

Fig. 2 Representative ultrasound images show selected regions of interest at the near and far field of the liver parenchyma from a representative normal (left) and obese (right) NHP (top) and average echo-intensity of near and far liver parenchyma, respectively (Left) and echo-intensity attenuation rate (HA, Right) in the control and obese groups.

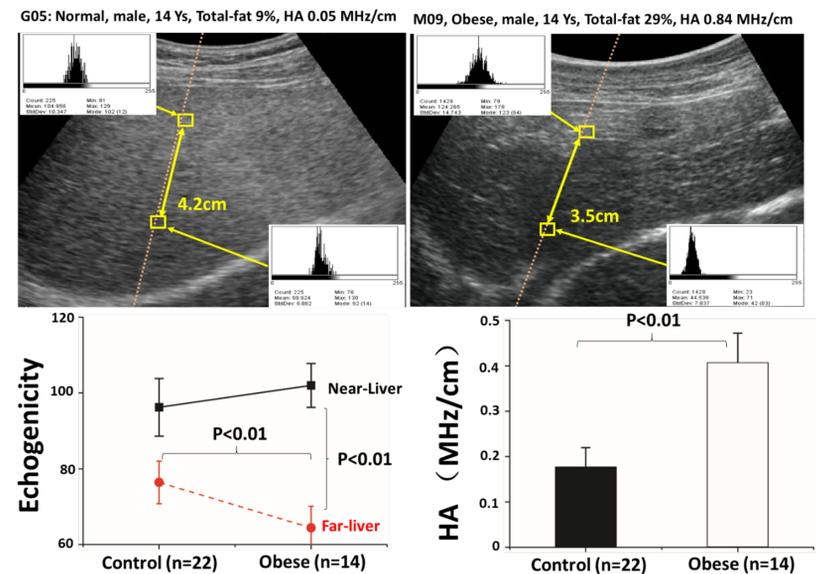

Fig. 3 Correlation between hepatic/renal echo-intensity ratio (H/R) with liver fibrosis indices: A. Fibrosis-4 (FIB4); B. AST to Platelet Ratio Index (APRI); C. BMI, AST/ALT ratio, Diabetes score (BARD); D. Serum cyokeratin 18 fragment (CK-18); and E. Hepatic echo-intensity attenuation rate (HA)

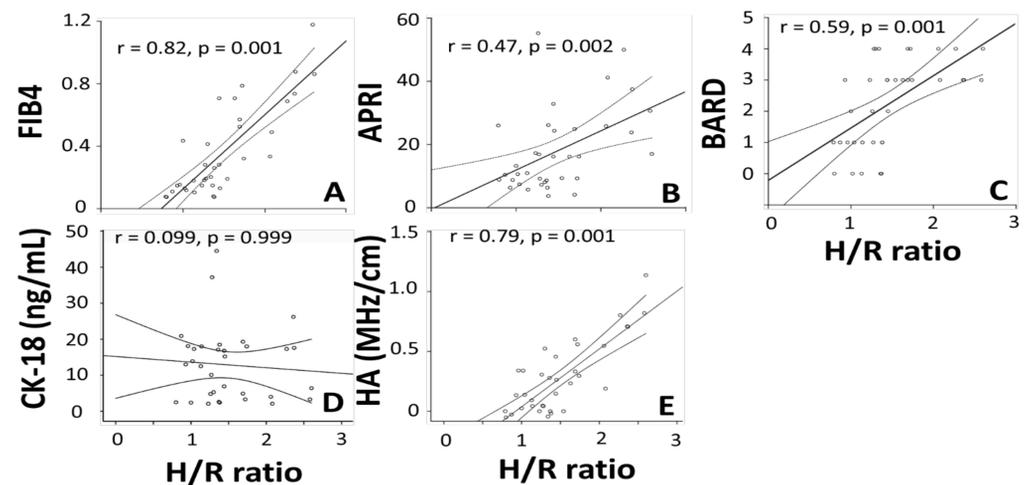

Table 1: Characterization of monkeys for hepatic/renal echo-intensity ratio (H/R)

	H/R < 1.4 (n=20)	H/R > 1.4 (n=16)	p value
General Characterization			
Age (yr)	12.1±0.8	12.6±1.3	0.359
BW(kg)	9.5±0.6	9.1±0.8	0.334
BMI (kg/m ²)	13.6±0.6	13.8±0.9	0.100
WC (cm)	44.8±1.9	46.7±3.0	0.292
Total-fat (%)	16.5±2.5	18.8±3.4	0.276
Trunk-fat (%)	19.4±3.0	22.1±3.9	0.281
FBG (mg/dL)	111.1±14.2	119.9±12.6	0.049
HbA1c (%)	5.1±1.0	5.9±0.9	0.117
CHO (mg/dL)	116.4±6.5	108.4±5.5	0.182
HDL (mg/dL)	47.0±3.2	49.8±3.0	0.334
LDL (mg/dL)	46.6±4.3	43.8±5.3	0.342
TG (mg/dL)	100.0±17.2	110.6±17.6	0.051
Liver Fibrosis Indices			
FIB4	0.25±0.0	0.61±0.1	0.000
BARD	1.5±0.3	3.2±0.2	0.000
APRI	10.5±1.2	28.1±3.2	0.000
CK-18 (ng/mL)	13.8±2.7	11.5±2.1	0.529
ALT (IU/L)	38.2±5.2	59.1±7.9	0.022
AST (IU/L)	34.8±3.9	65.0±7.3	0.001
Platelet (10 ⁹ /μL)	340.8±17.1	270.9±37.4	0.039
Liver Ultrasound			
HA (MHz/cm)	0.18±0.04	0.40±0.06	0.005

Table 2. Univariable and multivariable analysis of the risk factors associated with hepatic/renal echo-intensity ratio (H/R)

	OR	95% CI for OR	p value
General Characterization			
Age (>10 yr)	1.4	0.3-5.6	0.636
BW(> 9.3 kg)	1.9	0.5-7.1	0.366
BMI (> 13.5 kg/m ²)	4.1	1.0-16.6	0.049
WC (> 45 cm)	1.6	0.4-5.9	0.503
Total-fat (> 20 %)	6.5	7.2-5.7	0.017
Trunk-fat (> 20 %)	3.0	0.8-11.9	0.065
FBG (> 85 mg/dL)	1.7	1.0-2.4	0.047
HbA1c (> 6 %)	1.7	1.0-2.5	0.037
CHO (> 200 mg/dL)	1.2	0.3-4.4	0.821
HDL (< 35 mg/dL)	1.0	0.2-3.6	0.940
LDL (> 140 mg/dL)	0.8	0.4-1.0	0.506
TG (> 150 mg/dL)	3.8	2.9-4.8	0.030
Liver Fibrosis Indices			
FIB4 (> 3.6)	19.8	3.2-120.0	0.001
BARD (> 2)	27.9	3.0-257.3	0.003
APRI (> 18)	5.0	1.2-20.9	0.028
CK-18 (> 13 ng/mL)	0.9	0.2-3.6	0.881
ALT (> 40 (male), 31 (female) IU/L)	1.2	1.0-1.9	0.041
AST (> 37 (male), 31 (female) IU/L)	3.2	1.2-5.2	0.000
Platelet count (> 310 10 ⁹ /μL)	0.3	0.1 - 0.2	0.091
Liver Ultrasound			
HA (> 0.19 MHz/cm)	13.0	2.6-65.2	0.002

SUMMARY

- Noninvasive ultrasonography in combination with biomarkers can be used routinely as an aid for detection and monitoring of NAFLD/NASH disease progression
- We used the hepatic-renal echogenicity ratio to quantify the degree of hepatic lipidosis and fibrosis and found it could be well correlated to several relevant biomarkers, such as serum cyokeratin 18 and Fibrosis-4
- Further investigation and refinement of noninvasive sonographic techniques in NHPs will aid in the understanding and diagnosis of NAFLD/NASH in a human clinical setting